Assessment of Coronary Plaque With Optical Coherence Tomography and High-Frequency Ultrasound

Parth Patwari, MD, Neil J. Weissman, MD, Stephen A. Boppart, PhD, Christine Jesser, BS, Debra Stamper, PhD, James G. Fujimoto, PhD, and Mark E. Brezinski, MD, PhD

This study compares the ability of intravascular optical coherence tomography (OCT) and high-frequency intravascular ultrasound (IVUS) to image highly stenotic human coronary arteries in vitro. Current imaging modalities have insufficient resolution to perform risk stratification based on coronary plaque morphology. OCT is a new technology capable of imaging at a resolution of 5 to 20 μ m, which has demonstrated the potential for coronary arterial imaging in prior experiments. Human postmortem coronary arteries with severely stenotic segments were imaged with catheter-based OCT and IVUS. The OCT system had an axial resolution of 20 μ m and a

ptical coherence tomography (OCT) is a new modality for high-resolution, cross-sectional, intravascular imaging.¹ OCT is analogous to B-mode ultrasound but measures back-reflected infrared light instead of acoustical waves. The time for the light to be reflected back, or echo delay time, is used to measure distances. However, because the velocity of light is much greater than the velocity of sound, this time delay is too short to be measured electronically, as in ultrasound. Instead, OCT uses a technique known as low-coherence interferometry, which has previously been described in detail.^{1,2} The greatest advantage of OCT is its resolution of 5 to 20 μ m, at least an order of magnitude higher than that of highfrequency ultrasound. Already in clinical use for imaging the retina through the transparent structures of the eye,³ OCT has recently been applied to the more challenging problem of imaging nontransparent tissues.^{2,4–8} The present study achieves 2 objectives. First, a direct comparison is made between a catheterbased OCT imaging system and a state-of-the-art in-

From the Department of Electrical Engineering and Computer Science and Research Laboratory of Electronics, Massachusetts Institute of Technology, Cambridge, Massachusetts; Division of Cardiology, Georgetown Medical Center, Washington, DC; Department of Biology, King's College, Wilkes-Barre, Pennsylvania; and Department of Medicine, Harvard Medical School, Massachusetts General Hospital, Boston, Massachusetts. This study was supported in part by contracts NIHRO1-AR44812-01, NIH-9-RO1-CA75289-01, NIH-9-RO1-EY11289-10, and NIH-1-R29-HL55686-01A1 from the National Institutes of Health, Bethesda, Maryland; and contract 96-0205 from the Whitaker Foundation. Manuscript received May 13, 1999; revised manuscript received and accepted October 20, 1999.

Address for reprints: Mark E. Brezinski, MD, PhD, Office 36-357, Massachusetts Institute of Technology, Cambridge, Massachusetts 02139. transverse resolution of 30 μ m. OCT was able to penetrate and image near-occlusive coronary plaques. Compared with IVUS, these OCT images demonstrated superior delineation of vessel layers and lack of ring-down artifact, leading to clearer visualization of the vessel plaque and intima. Histology confirmed the accuracy and high contrast of vessel layer boundaries seen on OCT images. Thus, catheter-based OCT systems are able to image near-occlusive coronary plaques with higher resolution than that of IVUS. ©2000 by Excerpta Medica, Inc.

(Am J Cardiol 2000;85:641-644)

travascular ultrasound (IVUS) system. Second, the study addresses whether OCT has sufficient penetration to image through severely stenotic coronary arteries.

METHODS

Human coronary arteries were obtained within 6 hours of postmortem examination. The sample was stored at 0°C in isotonic saline with 0.1% sodium azide before imaging, and immersed in a saline bath during the process of imaging with IVUS and OCT. After imaging, the artery was fixed, decalcified, sectioned, and stained with hematoxylin and eosin for routine light microscopic examination. Tissue registration was achieved through the combination of sutures, placed in the vessel as markers during pullback, and a visible light-guiding beam that allowed OCT imaged sites to be marked externally with microapplication of dye.

IVUS imaging was performed by an experienced and blinded operator with a 2.9Fr, 30-MHz ultrasound catheter (Microview, CVIS/SciMed, Sunnyvale, California) using the CVIS/SciMed platform. The images were obtained during an automated pullback of the imaging catheter at a rate of 0.5 mm/s after optimization of gain and contrast settings and recorded on videotape (super VHS format).

OCT imaging of the in vitro arteries was performed with a catheter-based system. The OCT system used in this experiment performed imaging with near-infrared light, which had a median wavelength of 1,310 nm and produced an axial resolution of 20 μ m. The confocal parameter, or the optics of the catheter, determines the transverse resolution, which is 30 μ m at the focal point. The axial resolution has been experimen-

©2000 by Excerpta Medica, Inc. All rights reserved. The American Journal of Cardiology Vol. 85 March 1, 2000



FIGURE 1. A photograph of the OCT catheter. The OCT catheter, shown with a penny and scale bar for comparison, is 1 mm in diameter. The catheter sheath remains stationary while a cable (A) rotates an optical fiber that transmits the OCT signal. A rectangular prism (B) focuses the light, and the triangular mirror (C) reflects the light radially.

tally verified by measuring the reflection from a mirror of the OCT signal (point-spread function).⁷ The OCT imaging catheter, shown in Figure 1, is 1 mm in diameter. Inside a stationary sheath, a rotating lens directs light radially to produce a cross-sectional image of the artery. The images were oversampled at a rate of 300 pixels over a 3-mm radial depth for each of 600 radial scans over the circumference of the vessel. At this image size, each cross-sectional image was acquired in approximately 80 seconds. To produce a sequence of OCT images over the entire length of the artery, pullback of the catheter was performed to acquire cross-sectional images at 250- μ m intervals.

RESULTS

Consistent with previous work,² OCT images of plaque correlate with histopathology (Figure 2). Most significantly, OCT images demonstrate relatively good contrast among the layers of the vessel wall. This allows clear delineation of the tunica intima and tunica media. Histology confirms the presence and morphology of the intimal hyperplasia seen in OCT images of this vessel.

Cross-sectional, catheter-based OCT and ultrasound images from selected sites of an in vitro human coronary artery are shown in Figure 3. OCT images demonstrate superior resolution compared with corresponding highfrequency ultrasound images. In addition to better delineation of the tunicae intima and media, the ability of OCT to demonstrate plaque morphology was particularly noteworthy. In these severely stenotic plaques, imaging was achieved with OCT through the plaque and media to the early adventitia. As expected, IVUS consistently imaged deeper into the adventitia than OCT. However, the IVUS image does not penetrate the plaque any deeper than the OCT image, probably due to the inability of acoustical energy to penetrate calcified tissue. The ability of OCT to penetrate calcified samples has been

previously noted.² Futhermore, in IVUS images a "ringdown" artifact appears, obscuring portions of the image near the transducer. In OCT images, no ring-down effect was noted, although rings did occur in the image due to internal reflections within the catheter.

DISCUSSION

The greatest advantage of OCT as an imaging modality is its resolution. In this work, OCT demonstrated qualitatively superior delineation of plaque morphology when compared with IVUS, a result that is consistent with the higher resolution of OCT as determined by the point-spread function.7 The resolution of the current OCT system was 20 μ m compared with 110 μ m for a 30-MHz IVUS. Should IVUS systems become available at 50 MHz, the maximum resolution would still be no greater than 70 μ m.⁹ The maximum resolution of OCT appears limited physically only by the diffraction limit of light at 1,300 nm, which is <100 nm.¹⁰ OCT systems are already in use with axial resolutions $<4 \mu m$. These systems may ultimately be of use in cardiology for the identification of subcellular structures.11 However, to perform imaging at this resolution through a catheterbased approach, a more complex catheter design would be required to compensate for the relatively short confocal parameter.

Additional advantages of OCT are the small, lowcost catheters and the lack of a ring-down effect. Unlike an ultrasound catheter, OCT catheters contain no transducers within their body. They consist of simple light-directing devices (optical fiber, lens, prism, and so forth), making them relatively inexpensive. The ring-down effect in ultrasound systems is well documented as a cause of artifacts in ultrasound images.12 It results from the finite time required for the transducer to alternate between its signal generation and reception functions. This does not occur with OCT because the source and detector are separate elements. The OCT images in this study do demonstrate an artifact consisting of a series of rings. However, this artifact is distinct from the ring-down effect in that it is caused by refractive index mismatches between components of the catheter, and results in a series of sharp lines that do not obscure the image. This artifact will likely be dramatically reduced with future embodiments as index-matching among catheter components is refined.

Future work will focus on reducing catheter size and increasing frame rates. The size of the current 2.9Fr prototype was limited to the radius of a speedometer cable, with the optical fiber itself having a diameter of only 124 μ m. It is anticipated that future catheters will have a substantially smaller cross-sectional diameter through the use of smaller mechanical components. The frame rate is primarily determined by how quickly the path length can be changed in the reference arm. The acquisition rate in this study was approximately 80 s/image, which is not sufficient for use in the vascular system. However, clincally rele-

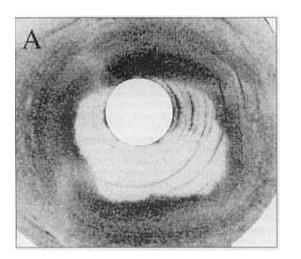

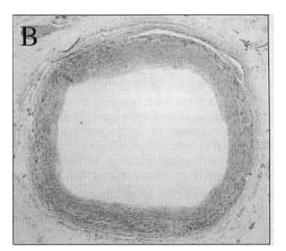

<u>1 mm</u>

FIGURE 2. A comparison of OCT and histology of a human coronary artery. The OCT image (A) is notable for its clear delineation of the tunicae intima, media, and adventitia. Hematoxylin-eosin-stained sections of the artery (B) verify the intimal hyperplasia and the resolution of the vessel layers seen on the OCT image.

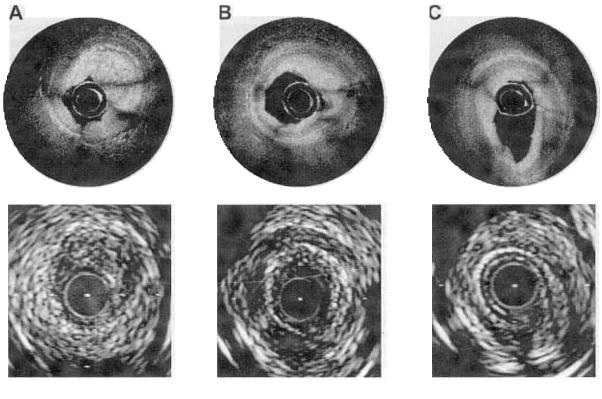

1 mm

FIGURE 3. Comparison of OCT with high-frequency ultrasound in a human postmortem coronary artery. The OCT images have been inverted for comparison with ultrasound images. The proximal end of the artery (A) contains a near-occlusive plaque. Note that OCT is able to image through the full thickness of the plaque. An OCT image from more distal in the vessel (B) demonstrates high-resolution delineation of all the layers of the vessel wall. Distal to the stenotic area (C), an OCT image unambiguously identifies the vessel lumen, whereas ring-down artifact obscures the lumen in the corresponding IVUS image.

METHODS/IMAGING OF PLAQUE WITH OCT AND IVUS 643

vant OCT systems with acquisition rates as high as 4 frames/s have been used for in vivo imaging.^{8,13} Furthermore, acquisition at a video rate (30 frames/s) is anticipated with future advances in reference arm technology.

The greatest limitation of OCT is the reduced effectiveness associated with imaging through blood.13 The large number of red cells per volume of blood leads to a large amount of light scattering. Currently, the most effective method for addressing this issue is bulk removal with saline flushing. In vivo, intra-arterial experiments have demonstrated that injection of relatively small volumes of saline allow unimpeded OCT imaging.¹³ In addition, it may be possible to improve OCT imaging through blood by index-matching for the red blood cells, thereby reducing light scattering (M.E. Brezinski, unpublished data). If saline injection is ultimately required for in vivo use, clinicians will need to balance the information gained from increased resolution against the increase in procedure time in evaluating the effectiveness of OCT.

2. Brezinski ME, Tearney GJ, Bouma BE, Izatt JA, Hee MR, Swanson EA,

Southern JF, Fujimoto JG. Optical coherence tomography for optical biopsy: properties and demonstration of vascular pathology. *Circulation* 1996;93:1206-1213.

3. Hee MR, Izatt JA, Swanson EA, Huang D, Schuman JS, Lin CP, Puliafito CA, Fujimoto JG. Optical coherence tomography of the human retina. Arch Opthalmol 1995;113:325–332.

4. Fujimoto JG, Brezinski ME, Tearney GJ, Boppart SA, Bouma BE, Hee MR, Southern JF, and Swanson EA. Optical biopsy and imaging using optical coherence tomography. *Nature Med* 1995;1:970–972.

5. Schmitt JM, Yadlowsky M, Bonner RF. Subsurface imaging of living skin with optical coherence microscopy. *Dermatology* 1995;191:93–98.

6. Brezinski ME, Tearney GJ, Bouma BE, Boppart SA, Hee MR, Swanson EA, Southern JF, Fujimoto JG. Imaging of coronary artery microstructure with optical coherence tomography. *Am J Cardiol* 1996;77:92–93.

7. Brezinski ME, Tearney GJ, Weissman NJ, Boppart SA, Bouma BE, Hee MR, Weyman AE, Swanson EA, Southern JF, Fujimoto JG. Assessing atherosclerotic plaque morphology: comparison of optical coherence tomography and high frequency ultrasound. *Heart* 1997;77:397-403.

8. Tearney GJ, Brezinski ME, Bouma BE, Boppart SA, Pitris C, Southern JF, Fujimoto JG. In vivo endoscopic optical biopsy with optical coherence tomography. *Science* 1997;276:2037–2039.

9. Foster FS, Knapik DA, Machado JC, Ryan LK, Nissen SE. High-frequency intracoronary ultrasound imaging. Semin Intervent Cardiol 1997;2:33-41.

10. Parsa P, Jacques SL, Nishioka NS. Optical properties of rat liver between 350 and 2200 nm. *Applied Optics* 1989;28:2325-2330.

 Boppart SA, Bouma BE, Pitris C, Southern JF, Brezinski ME, Fujimoto JG. In vivo subcellular optical coherence tomography imaging in *Xenopus laevis*: implications for the early diagnosis of neoplasms. *Nature Med* 1998;4:861-865.
Linker DT, Kleven A, Gronningsaether A, Yock PG, Angelsen BA. Tissue characterization with intra-arterial ultrasound: special promise and problems. *Int Cardiol Imag* 1991;6:255-263.

13. Fujimoto JG, Boppart SA, Tearney GJ, Bouma BE, Pitris C, Brezinski ME. High resolution in vivo intraarterial imaging with optical coherence tomography. *Heart* 1999;82:128–133.

^{1.} Huang D, Swanson, EA, Lin CP, Schuman JS, Stinson WG, Chang W, Hee MR, Flotte T, Gregory K, Puliafito CA, Fujimoto JG. Optical coherence tomography. *Science* 1991;254:1178-1181.